

RESEARCH ARTICLE

Open Access



# Keratin 19 as a key molecule in progression of human hepatocellular carcinomas through invasion and angiogenesis

Masato Takano<sup>1\*</sup>, Keiji Shimada<sup>2</sup>, Tomomi Fujii<sup>2</sup>, Kohei Morita<sup>1</sup>, Maiko Takeda<sup>1</sup>, Yoshiyuki Nakajima<sup>3</sup>, Akitaka Nonomura<sup>4</sup>, Noboru Konishi<sup>2</sup> and Chiho Obayashi<sup>1</sup>

## Abstract

**Background:** Keratin (K) 19-positive hepatocellular carcinoma (HCC) is well known to have a higher malignant potential than K19-negative HCC. However, the molecular mechanisms involved in K19-mediated progression of HCC remain unclear. We attempted to clarify whether K19 directly affects cell survival and invasiveness in association with cellular senescence or epithelial-mesenchymal transition (EMT) in K19-positive HCC.

**Methods:** K19 expression was analysed in 136 HCC surgical specimens. The relationship of K19 with clinicopathological factors and survival was analysed. Further, the effect of K19 on cell proliferation, invasion, and angiogenesis was examined by silencing *K19* in the human HCC cell lines, HepG2, HuH-7, and PLC/PRF/5. Finally, we investigated HCC invasion, proliferation, and angiogenesis using K19-positive HCC specimens.

**Results:** Analysis of HCC surgical specimens revealed that K19-positive HCC exhibited higher invasiveness, metastatic potential, and poorer prognosis. In vitro experiments using the human HCC cell lines revealed that *K19* silencing suppressed cell growth by inducing apoptosis or upregulating *p16* and *p27*, resulting in cellular senescence. In addition, transfection with *K19* siRNA upregulated E-cadherin gene expression, significantly inhibited the invasive capacity of the cells, downregulated angiogenesis-related molecules such as *vasohibin-1* (*VASH1*) and *fibroblast growth factor 1* (*FGFR1*), and upregulated *vasohibin-2* (*VASH2*). K19-positive HCC specimens exhibited a high MIB-1 labelling index, decreased E-cadherin expression, and high microvessel density around cancer foci.

**Conclusion:** K19 directly promotes cancer cell survival, invasion, and angiogenesis, resulting in HCC progression and poor clinical outcome. K19 may therefore be a novel drug target for the treatment of K19-positive HCC.

**Keywords:** Keratin 19, Hepatocellular carcinoma, Senescence, Apoptosis, Angiogenesis

## Background

Liver cancer is the second leading cause of cancer death in men worldwide. In 2012, the incidence of liver cancer was estimated at 782,500 and 745,500 deaths were associated with this disease [1]. Primary liver cancers have traditionally been classified into hepatocellular carcinoma (HCC) and cholangiocellular carcinoma (CCC) originating from hepatocytes and cholangiocytes, respectively [2]. In normal human liver, hepatocytes typically express keratin (K) 8 and K18, while bile duct cells

predominantly express K7 and K19 [3]. In previous studies, a subset of HCC was observed to express K19 [3–10]. Durnez et al. [4] showed that K19-positive HCC cells were characterized by an oval nucleus and a narrow rim of cytoplasm, resembling non-neoplastic hepatic progenitor cells. Given this phenotype, these researchers hypothesized that these cells may be derived from progenitor cells that have the bipotential to differentiate into both hepatocytes and cholangiocytes. Interestingly, K19-positive HCC had a significantly higher incidence of early recurrence and metastasis to extrahepatic organs, including regional lymph nodes, compared to K19-negative (conventional) HCC [5]. Aggressive clinical behavior and poor prognosis of K19-positive HCC are

\* Correspondence: [tkn@narmed-u.ac.jp](mailto:tkn@narmed-u.ac.jp)

<sup>1</sup>Departments of Diagnostic Pathology, Nara Medical University School of Medicine, 840 Shijo-cho, Kashihara, Nara 634-8521, Japan  
Full list of author information is available at the end of the article



**Table 1** List of antibodies for immunohistochemistry

Primary antibody	Clone	Species	Source	Dilution	Staining reagent
K19	B170	Mouse	Leica Biosystems, Nussloch, Germany	1:300	DAB
E-cadherin	36B5	Mouse	Leica Biosystems	1:50	AP
Ki-67	MIB-1	Mouse	Life Technologies, Carlsbad, CA, USA	Predilution	DAB
CD31	JC70A	Mouse	DAKO, Glostrup, Denmark	1:200	DAB
VASH1	4A3	Mouse	Abnova, Taipei, Taiwan	1:1500	DAB

Abbreviations: DAB diaminobenzidene, AP alkaline phosphatase

thought to be due to frequent vascular invasion, poor differentiation, or high proliferative activity of these cells, as identified by immunohistochemical assessment of Ki-67 [3, 6, 8]. Several studies using a tissue microarray or snap-frozen human HCC tissue samples demonstrated that both protein and mRNA levels of the molecules associated with epithelial-mesenchymal transition (EMT), such as vimentin, S100A4, and snail, were highly elevated, but decreased expression of E-cadherin was observed less frequently in K19-positive HCC [8].

The mechanisms responsible for the increased malignancy of K19-positive HCC compared to conventional K19-negative HCC have been previously explored in the study by Govaere et al. [11]. In the present study, we attempted to clarify whether K19 affects cell survival and invasiveness directly in association with cellular senescence or EMT in K19-positive HCC.

## Methods

### Patients and tissue specimens

Tissue specimens were collected from 136 patients with HCC who underwent primary curative hepatectomy at the Nara Medical University Hospital, during the period between 2007 and 2012. No other treatments were given before resection. There were 103 men and 33 women with an age range of 29 to 84 (mean 69) years. Of the 136 HCC cases, 33 (24.3%) were positive for hepatitis B virus surface antigen (HBsAg), 62 (45.6%) were positive for hepatitis C virus antibody (HCVAb), and 43 (31.6%) were negative for both HBsAg and HCVAb. The follow-up period from surgical treatment until death due to HCC (16 cases) or the end of this study was 30 to 2550 days (mean 1100 days).

Tissues were fixed in 10% formalin, embedded in paraffin, cut into 3  $\mu$ m sections, and mounted on silane-coated slides. One section from each tissue was stained with hematoxylin and eosin for histological examination. The diagnosis of HCC was based on WHO criteria [2]. Recurrence was diagnosed by biochemical tests (tumour marker; Alpha-fetoprotein, protein induced by vitamin K absence or antagonist-II), sonograms, computed tomography (CT) and magnetic resonance imaging (MRI). Written informed consent was obtained from all patients

before treatment, according to our institutional guidelines. This study was approved by the institutional review board.

### Immunohistochemistry

Immunohistochemical study was performed on paraffin sections using a BOND MAX Automated Immunohistochemistry Vision Biosystem (Leica Microsystems, Wetzlar, Germany). For antigen retrieval step, Bond Epitope Retrieval Solution 1 (citrate-based solution, pH 6.0) (Leica Biosystems, Nussloch, Germany) was used. Antibodies for immunohistochemistry are listed in Table 1.

**Table 2** The sequences of the primers for PCR used in this study

Gene	Sequences (5'-3')
Actin	ATGGGTCAGAAGGATTCCTATGT
	GAAGGTCTCAAACATGATCTGGG
K19	TACAGCCACTACTACAGACCATC
	AGAGCCTGTTCCGCTCAAAC
E-cadherin	CAGCGTGTGACTGTGAAGG
	CAGCAAGAGCAGCAGAATCAGAA
vimentin	TGGCCGACGCCATCAACACC
	CACCTCGACGCGGCTTTGT
p16	GCTTCCTGGACACGCTGGT
	CGGGCATGGTTACTGCCTCG
p27	CCGGCTAACTCTGAGGACAC
	TTGCAGGTCGCTTCCTTATT
N-cadherin	ACGCCGAGCCCCAGTATC
	GGTCATTGTCAGCCGCTTAAG
snail	CCTGCTCTCGGAACCT
	TTGAGCGGTGAGCGAAGG
vasohibin-1 (VASH1)	ACATGCGGCTCAAGATTGGC
	TCACCCGAGGGCCGCTCTT
vasohibin-2 (VASH2)	CAGGGACATGAGAATGAAGATCCT
	CAGGCAGTGCAGGCGACT
FGFR1	GCCTGAACAAGATGCTCTCC
	CAATATGGAGCTACGGGCAT

Abbreviations: K keratin, FGFR fibroblast growth factor

**Table 3** Comparison of clinicopathologic features between K19-positive and K19-negative HCC ( $n = 136$  cases)

Features	K19-positive group [n = 12 (8.8%)]	K19-negative group [n = 124 (91.2%)]	P value
Age (years, mean $\pm$ SD)	60.1 $\pm$ 16.4	69.7 $\pm$ 9.32	0.002
Gender (male:female) (male%)	5:7 (41.7)	98:26 (79.0)	0.004
Infection			
HBV (%)	4 (33.3)	29 (23.4)	0.443
HCV (%)	4 (33.3)	58 (46.8)	0.372
Non-HBV, non- HCV (%)	4 (33.3)	39 (31.5)	0.894
Cirrhosis (%)	3 (25.0)	40 (32.3)	0.606
Tumour size (mm, mean $\pm$ SD)	42.2 $\pm$ 33.3	37.0 $\pm$ 24.8	0.505
Multiple tumours (%)	2 (16.7)	14 (11.3)	0.581
TNM stage			<0.001
I-II (%)	4 (33.3)	63 (50.8)	
III-IV (%)	8 (66.6)	61 (49.2)	
Differentiation			<0.001
Well (%)	0 (0)	33 (26.6)	
Moderate (%)	7 (58.3)	84 (67.7)	
Poor (%)	5 (41.7)	7 (5.6)	
Major vascular invasion (%)	3 (25.0)	3 (2.4)	<0.001
Microvascular invasion (%)	10 (83.3)	68 (54.8)	0.063
Tumour-capsule formation (%)	5 (41.7)	98 (79.0)	0.004
Fibrous stroma (%)	5 (41.7)	41 (33.1)	0.575
Necrosis (%)	9 (75.0)	34 (27.4)	<0.001
Recurrence (%)	5 (41.7)	54 (43.5)	0.977
Early recurrence <sup>a</sup> (%)	5 (41.7)	16 (12.9)	0.005
Extrahepatic recurrence (%)	5 (41.7)	13 (10.5)	0.002
Lung (%)	4 (33.3)	9 (7.3)	0.003
Bone (%)	1 (8.3)	2 (1.6)	0.130
Lymph nodes (%)	1 (8.3)	3 (2.4)	0.247
Adrenal gland (%)	0(0)	1 (0.8)	0.755

<sup>a</sup>Early recurrence within 6 months after surgery

Double immunostaining was carried out following manufacturer's protocols using K19 and the Bond Polymer Refine Detection kit (brownish colour, Leica Biosystems), and E-cadherin and the Bond Polymer Refine AP-Red Detection kit (red colour, Leica Biosystems). Bile ducts, liver, lymph nodes, vascular endothelium, and endothelial layer of the human placenta were used as positive control for K19, E-cadherin, Ki-67, CD31, and VASH1, respectively. Negative controls were carried out by substitution of the primary antibodies with non-immunized mouse serum, resulted in no signal detection (Additional file 1: Fig. S1). In this study, K19-positive HCC was defined as that in which >5% of total carcinoma cells showed immunoreactivity against K19. E-cadherin, Ki-67, and VASH1 positive cells were counted in 1000

cancer cells from K19-positive and K19-negative areas in K19-positive HCC specimens. The number of blood vessels in K19-positive and K19-negative HCC specimens, identified by CD31 around cancer foci, was counted in 10 high-power fields (100 $\times$ ).

#### Cell culture

The human HCC cell lines, HepG2, HuH-7, and PLC/PRF/5 were purchased from Japanese Collection of Research Bioresources Cell Bank (Osaka, Japan) and cultured in RPMI supplemented with 10% FBS.

#### Transfection of human K19 siRNA in vitro

The cells were seeded at 10<sup>5</sup> cells per well in 6-cm plates, and transfected with 100 nmol/L control RNA (Santa Cruz bio, Dallas, TX, USA) or human K19 siRNAs using Lipofectamine RNAiMAX (Life Technologies, Carlsbad, CA, USA), in accordance with the manufacturer's protocol. After culturing for the indicated time, the samples were removed and homogenized.

#### Quantitative real-time PCR

Template cDNA was synthesised from 1  $\mu$ g of total RNA using Primer Script RT reagent Kit (Takara, Shiga, Japan). The quantitative real-time PCR detection was performed using a SYBR<sup>®</sup> Premix Ex Taq kit (Takara). The amount of actin mRNA in each sample was used to standardise the quantity of each mRNA. The sequences of the primers used for PCR are shown in Table 2.

#### Cell proliferation assay

For the cell proliferation assay, the methane thiosulfonate (MTS) reagent was used as previously described [12–14]. All the experiments were performed in triplicate.

#### Cell invasion assay

In vitro invasion assays were performed using Matrigel invasion chambers (BD Biosciences, Bedford, MA, USA) as previously described [15]. Invading cells were counted under a light microscope. The experiment was repeated three times.

#### Senescence assay

Cells were fixed at 70% confluence and then incubated at 37 °C overnight with staining solution containing X-gal substrate (Senescence Detection kit, BioVision, Milpitas, CA, USA). Cells were then observed under a microscope for the presence of blue stain [16].

#### Detection of apoptosis

Liquid based cytology (LBC) was used to prepare the cell lines for apoptosis assay by terminal deoxynucleotidyl transferase-mediated deoxyuridine triphosphate-biotin nick end labelling (TUNEL) using the ApopTag



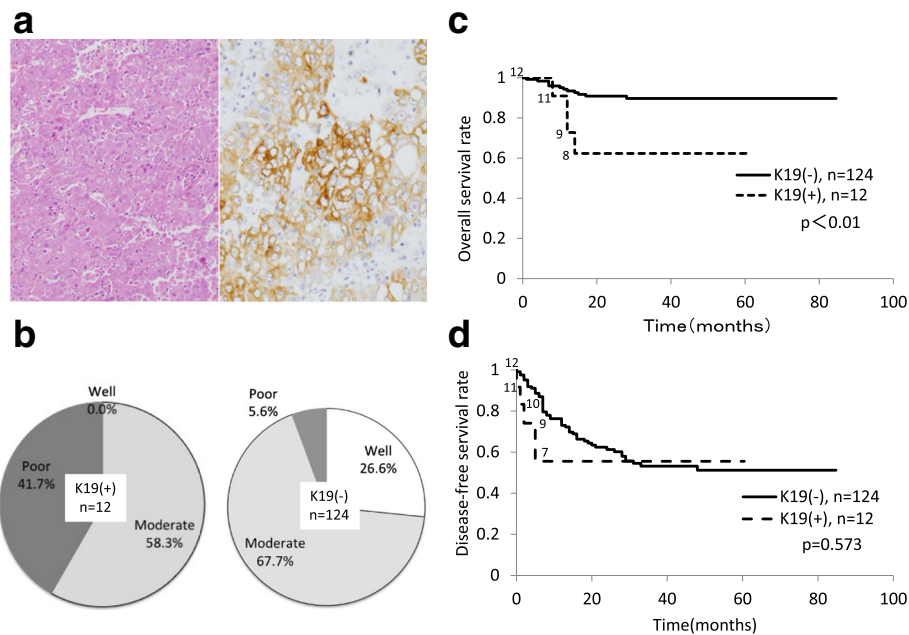

**Fig. 1** Clinicopathological features of K19-positive HCC. **a** A sample of K19-positive HCC specimen stained with hematoxylin and eosin (HE) and K19 immunostaining. Original magnifications:  $\times 100$  (HE),  $\times 200$  (CK19). **b** Poorly differentiated HCC more frequently expressed K19. **c** Overall survival rate and **d** disease-free survival rate after primary curative hepatectomy of HCC patients with or without K19 expression. K19-positive group had significantly lower overall survival rate than K19-negative group. Disease-free survival rate was not correlated with K19 expression. However, during an early phase, disease-free survival curve was lower in K19-positive group than in K19-negative group. The number of patients at risk at each time interval in K19 positive group is showed beside each graph

in situ apoptosis detection kit (Oncor, Gaithersburg, MD, USA) [17]. We identified cells showing darkly stained nuclei or nuclear fragments as TUNEL-positive apoptotic cells, and counted those in several high-power fields.

#### Statistical analysis

Differences in continuous variables were analysed using ANOVA or nonparametric tests (Mann-Whitney and Kruskal-Wallis tests). All the experimental results were analysed using the 1-way analysis of variance and Tukey's post-hoc test. The 2-tailed student's t-test was used to compare 2 data points. The survival curves were calculated by the Kaplan-Meier method, and the differences between curves were analysed by the log-rank test. Multivariate analysis for overall survival was performed using a Cox regression model with forward stepwise selection. The results were considered to be statistically significant if  $p < 0.05$ .

## Results

### Clinicopathological features and prognosis of K19-positive HCC

Out of the total 136 HCC cases, 12 K19-positive HCC cases (8.8%) were examined in the present study (Fig. 1a).

Results of an analysis of the relationship between K19 expression and various clinicopathological parameters are summarized in Table 3. K19-positive HCC predominantly occurred in young, female patients. K19-positive HCC was also associated with TNM stage, tumour differentiation (Fig. 1b), major vascular invasion, tumour-capsule formation as well as tumour necrosis. Early recurrence (within 6 months after surgery) frequently occurred in K19-positive cases. The percentages of extrahepatic recurrence were 41.7 and 10.5% in K19-positive and K19-negative cases, respectively ( $p = 0.002$ ). Among the organs, metastasis to lung was most frequently observed in this study ( $p = 0.003$ ). There was no significant difference between K19 expression and HBV or HCV infection. The non-HBV/non-HCV group and other pathological parameters such as microvascular invasion and fibrous stroma were not statistically correlated with K19 expression.

Survival analysis demonstrated that patients with K19-positive HCC had significantly poorer overall survival than did patients with K19-negative HCC ( $p < 0.01$ ) (Fig. 1c). In contrast, there was no significant difference in disease-free survival ( $p = 0.573$ ) unless the data were analysed during an early phase (Fig. 1d). The multivariate analysis demonstrated that tumour size and necrosis were independent predictors of overall survival, but this



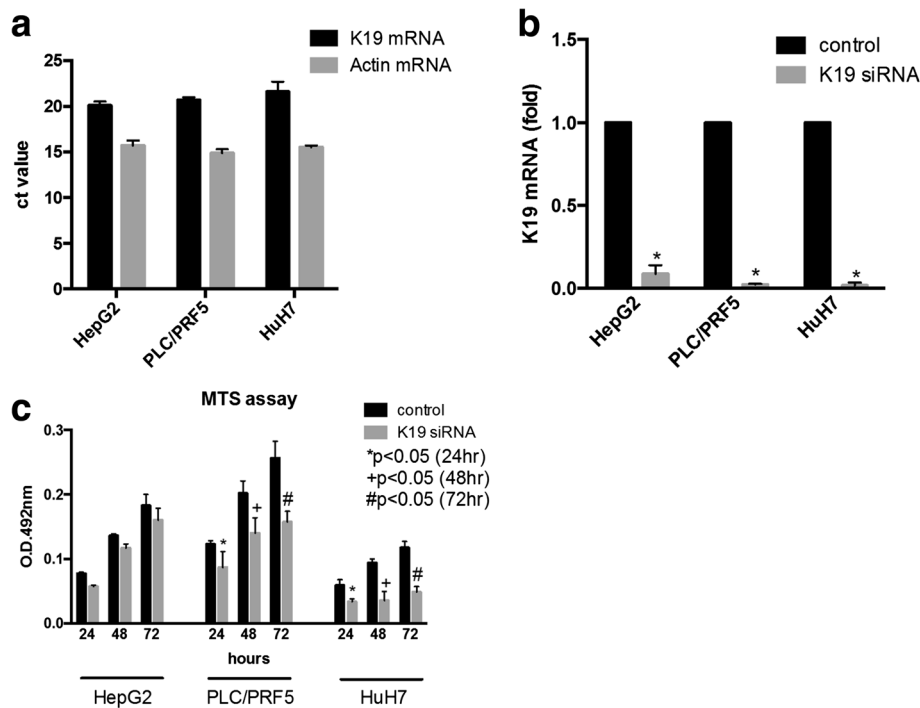

**Fig. 2** *K19* expression and cell growth in human HCC cell lines HepG2, PLC/PRF/5, and HuH-7. **a** Real-time PCR analysis revealed strong expression of *K19* in all cell lines. **b** *K19* expression in all cell lines was significantly reduced by transfection with siRNA for 72-h. **c** Cell proliferation assay using methane thiosulfonate (MTS) reagent showed suppression of *K19* inhibited tumour growth in PLC/PRF/5 and Huh-7 cells but not in HepG2 cells

was not the case with *K19* expression (Additional file 2: Table S1).

#### Induction of senescence and apoptosis by *K19* knockdown

In the current study, we used three human HCC cell lines, HepG2, PLC/PRF/5, and HuH-7, which express *K19* strongly, as determined by real-time PCR (Fig. 2a). *K19* expression was successfully suppressed by transfection with *K19* siRNA, followed by 72-h incubation (Fig. 2b). As shown in Fig. 2c, cell growth was significantly suppressed by *K19* knockdown in PLC/PRF/5 and HuH-7 cells but not in HepG2 cells. When PLC/PRF/5 cells were transfected with *K19* siRNA, senescence was induced, as assessed by SA- $\beta$ -gal assay (Fig. 3d). Furthermore, *K19* silencing upregulated mRNA levels of senescence-related genes such as *p16* and *p27* in PLC/PRF/5 cells (Fig. 3e). In LBC of HuH-7 cells, the number of apoptotic cells increased following *K19* knockdown (Fig. 3f). Considered together, it appears that *K19* knockdown induced apoptosis in HuH-7 cells and senescence in PLC/PRF/5 cells through the upregulation of *p16* and *p27* genes.

#### *K19* knockdown increased *E-cadherin* gene expression, and inhibited cancer invasion and angiogenesis

As stated above, cell growth was not significantly affected by *K19* siRNA transfection of HepG2 cells. In the

light of this result, we examined the effect of *K19* knockdown on cancer invasion and angiogenesis. Figure 3a and c indicate that *E-cadherin* gene expression and matrigel invasion capacity of HepG2 cells increased and decreased, respectively, following *K19* silencing. This suggests that *K19* could enhance cancer invasion through decreased *E-cadherin* gene expression in HCC cells. Gene expression levels of Vimentin, N-cadherin, and snail were not affected by *K19* knockdown (Fig. 3a). The expression of the angiogenesis-related genes *VASH1* and *FGFR1* decreased, while that of *VASH2* increased following *K19* knockdown in HepG2 cells (Fig. 3b). However, immunohistochemical analysis of HCC specimens indicated that *VASH1* is strongly expressed not only in *K19*-positive HCC cells, but also in *K19*-negative HCC cells. *VASH1* expression in HCC was not statistically correlated with *K19* expression. Finally, we examined the *E-cadherin* expression and the HCC proliferative activity in both *K19*-positive and *K19*-negative areas using human *K19*-positive HCC specimens. Double immunohistochemical staining clearly showed that the percentages of cells positive for *E-cadherin* were 27.2% in *K19*-positive areas and 61.7% in *K19*-negative areas ( $p < 0.01$ ) (Fig. 4a). In contrast, the Ki-67 proliferative index was higher in the *K19*-positive areas than in *K19*-negative areas (Fig. 4b). The Ki-67





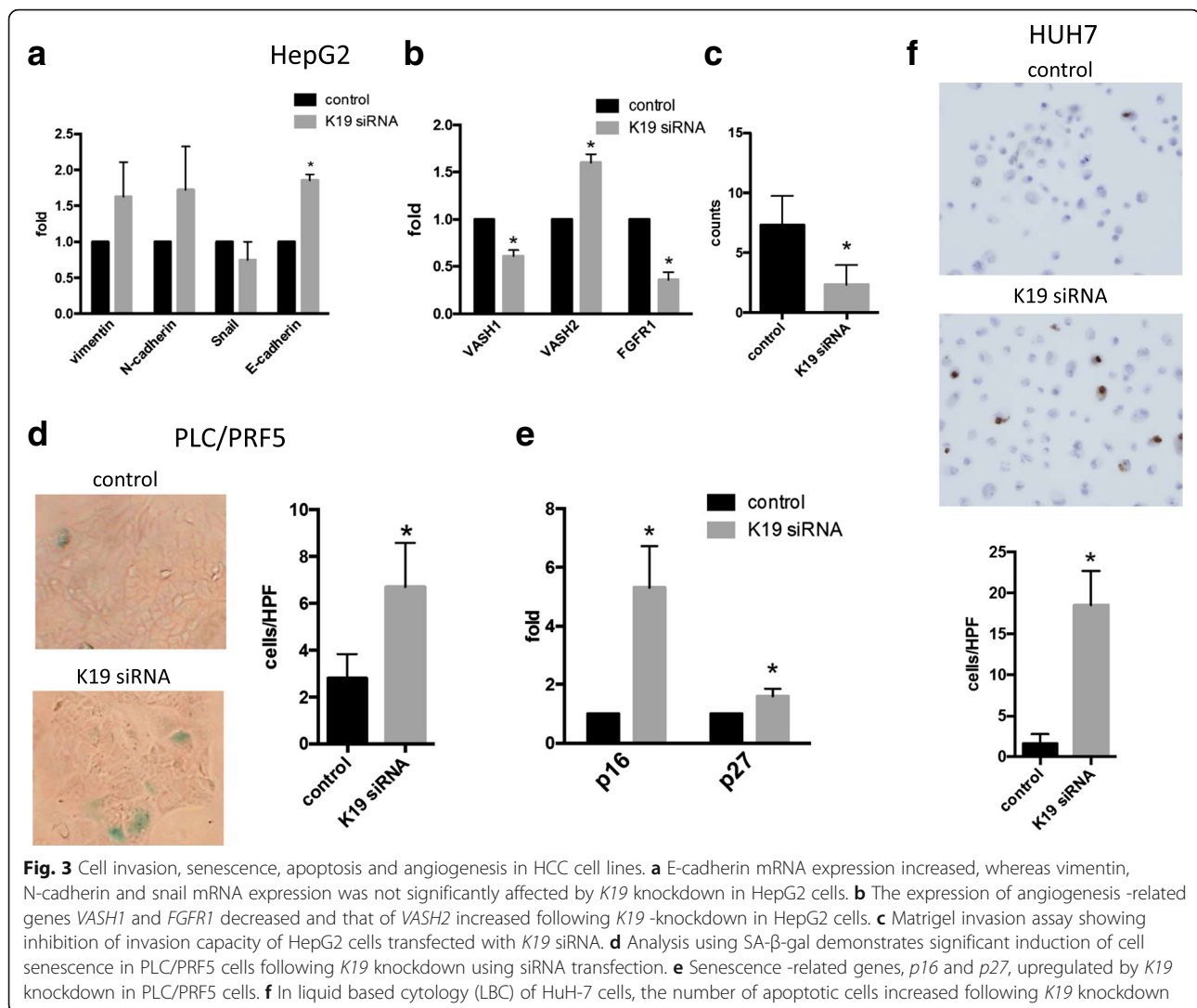

proliferative index in the K19-negative area was similar to that observed in the K19-negative HCC specimens. Furthermore, the number of blood vessels around cancer foci was significantly higher in K19-positive HCC specimens than in K19-negative HCC specimens (Fig. 4c). These pathological data were thus in agreement with the results from the in vitro experiments.

## Discussion

In the current study, we demonstrated that K19 promoted HCC invasion, proliferation, and angiogenesis, using in vitro experiments and immunohistochemistry. Survival analysis revealed that patients with K19-positive HCC had significantly poorer overall survival than did patients with K19-negative HCC, although K19 expression was not an independent predictor in the multivariate analysis for overall survival. In previous reports, K19-positive HCC demonstrated higher invasiveness,

greater metastatic potential, and poorer prognosis than did conventional HCC. Moreover, K19-positive HCC specimens examined had greater vessel invasion, poor differentiation, greater infiltrative growth, and more extrahepatic metastasis than did K19-negative HCC specimens [5, 8]. Although these pathological characteristics are well documented, the biological mechanisms involved in the aggressive behaviour of K19-positive HCC remain unclear.

The keratins, which are intermediate filament proteins, play several important roles within the cell. For instance, they maintain the mechanical stability and integrity of epithelial cells, as well as participate in several intracellular signalling pathways involved in coping with cell stress [18]. K19 is the smallest keratin, as it lacks the non- $\alpha$ -helical tail domain, which is typical of all other keratins [19]. This protein also appears functionally dispensable because *K19* knockout mice were viable, fertile, and



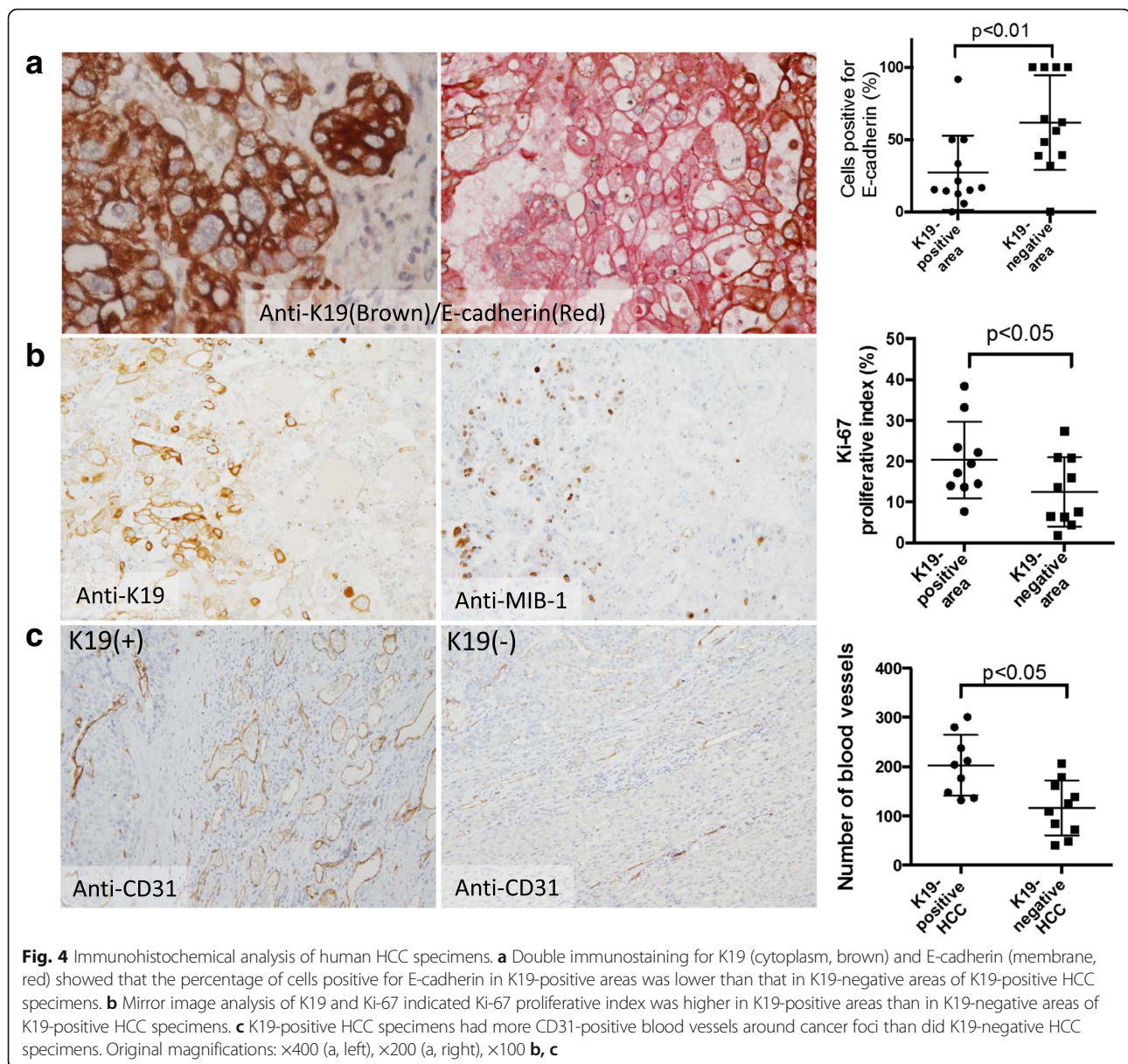

appear normal [20]. In the present study, K19 enhanced cancer invasion by decreasing E-cadherin expression, and promoted cell survival by suppressing the induction of senescence and apoptosis in HCC cells. However, the effects of K19 were not the same across all three cell lines used in this study, which may be due to differences in the roles of K19, such as in cellular differentiation, in the biological subtypes.

Ozturk et al. [21] reported that HCC cells bypass the senescence barrier by inactivating major senescence-related genes such as *p53*, *p16<sup>INK4a</sup>* and *p15<sup>INK4</sup>*. *p16* is well known to induce cell quiescence, which is tightly associated with cell differentiation. Thus, *K19* could inhibit HCC cell differentiation by regulating *p16*.

Apoptosis was induced by *K19* knockdown in vitro; however, the TUNEL assay did not indicate a significant difference in apoptosis induction between K19-positive and K19-negative HCC areas. The percentage of Ki-67-positive cells was statistically higher in K19-positive HCC areas than in K19-negative areas. Considered together with the in vitro data, K19 appears to promote HCC cell proliferation, and its suppression effectively inhibits tumour growth via induction of cytotoxicity.

Recently, Govaere et al. [11] reported for the first time that *K19* knockdown in HCC cell line resulted in reduced invasive ability. We found that *K19* promotes cancer invasion in HepG2 cells through the downregulation of E-cadherin gene expression. Gene expression of snail,

N-cadherin, and vimentin was not affected by *K19* knockdown. Kim et al. [8] reported that K19-positive HCC was not associated with loss of E-cadherin expression in tissue microarray study. Using double immunostaining of K19 and E-cadherin, we clearly showed that the percentage of cells positive for E-cadherin in K19-positive areas was lower than that in K19-negative areas of K19-positive HCC specimens. Decreased E-cadherin expression was also shown in invasive lobular carcinoma of the breast. In this case, E-cadherin downregulation is caused by promoter methylation, mutations, or loss of heterozygosity (LOH) [22]. The mechanism underlying the decrease in E-cadherin expression in K19-positive HCC should be one of the goals of future investigations.

We showed here that *K19* upregulated *FGFR1* and *VASH1* and downregulated *VASH2* in HCC cells. Moreover, immunochemical analysis showed increased blood vessels in K19-positive HCC. *FGFR1* is a receptor tyrosine kinase that activates endothelial-cell proliferation and migration [23]. Thus, it is expected that *FGFR1* could be a useful therapeutic target [24]. Recent investigations focused on the roles of *VASH1* and *VASH2* as new regulators in angiogenesis. *VASH1* is a negative feedback regulator of angiogenesis, whereas *VASH2* promotes angiogenesis [25, 26]. Several studies have shown that *VASH1* expression in HCC is associated with vascular invasion and poor prognosis [27, 28]. *VASH* may have different functions in HCC, and it is necessary to analyse its organ-specific functions. Immunohistochemical analysis of HCC specimens indicated that *VASH1* is strongly expressed not only in K19-positive but also in K19-negative HCC cells. We have not excluded the possibility that K19 might control other signals of *VASH1*-dependent angiogenesis in HCCs. *K19* may enhance tumour angiogenesis by regulating *FGFR1*, *VASH1*, and *VASH2* in HCC. Yoneda et al. [3] reported that epidermal growth factor (EGF) promoted growth and invasiveness in HCC, which was accompanied by increased K19 expression. EGF might be associated with tumour growth and invasion as a molecule downstream of K19.

## Conclusions

Our findings clearly indicate that K19 has a direct role in promoting HCC cell survival and invasion by inhibiting senescence and apoptosis and downregulating E-cadherin gene expression, respectively. In addition, *K19* enhanced angiogenesis by affecting the expression of angiogenesis-related genes such as *VASH1*, *VASH2*, and *FGFR1*. Thus, K19 directly promotes cancer cell survival, invasion, and angiogenesis. K19 could be a new target molecule for the development of therapies against K19-positive HCC.

## Additional files

**Additional file 1: Figure S1.** Positive and negative controls for immunohistochemistry. (PPTX 1056 kb)

**Additional file 2: Table S1.** Multivariate analysis for overall survival. (DOCX 13 kb)

## Abbreviations

EMT: Epithelial-mesenchymal transition; FGFR: Fibroblast growth factor; HBsAg: Hepatitis B virus surface antigen; HCC: Hepatocellular carcinoma; HCVAb: Hepatitis C virus antibody; K: Keratin; LBC: Liquid based cytology; TUNEL: Terminal deoxynucleotidyl transferase-mediated deoxyuridine triphosphate-biotin nick end labeling; VASH: Vasohibin

## Acknowledgement

We express our deep appreciation to Ms. Aya Asano for excellent technical assistance.

## Funding

This study financially supported by funds from the Department of Diagnostic Pathology, Nara Medical University.

## Availability of data and materials

The datasets supporting the conclusions of this article are included within the article. Any request of data and material may be sent to the corresponding author.

## Authors' contributions

MT designed the study with KS, TF, AN, NK and CO. MT, KS and TF also cultured cells, collected data, and drafted the manuscript. MT and AN participated in pathological diagnosis, and statistical analysis. YN obtained informed consent from patients and collected tissue samples with assistance from KM and MT. MT, KS, TF and NK interpreted results and prepared the manuscript. KS, NK and CO coordinated and designed the study and critically revised the manuscript. All authors read and approved the final manuscript.

## Competing interests

The authors declare that they have no competing interests.

## Consent for publication

Not applicable.

## Ethics approval and consent to participate

Written informed consent was obtained from all patients before treatment, according to our institutional guidelines. This study was approved by the Nara medical university institutional review board committee.

## Author details

<sup>1</sup>Departments of Diagnostic Pathology, Nara Medical University School of Medicine, 840 Shijo-cho, Kashihara, Nara 634-8521, Japan. <sup>2</sup>Department of Pathology, Nara Medical University School of Medicine, 840 Shijo-cho, Kashihara, Nara 634-8521, Japan. <sup>3</sup>Department of Surgery, Nara Medical University School of Medicine, 840 Shijo-cho, Kashihara, Nara 634-8521, Japan. <sup>4</sup>Hokuriku CPL, 15-36 Ninomiya-cho, Kanazawa, Ishikawa 920-0067, Japan.

Received: 31 August 2015 Accepted: 13 November 2016

Published online: 18 November 2016

## References

- Torre LA, Bray F, Siegel RL, Ferlay J, Lortet-Tieulent J, Jemal A. Global cancer statistics, 2012. *CA Cancer J Clin.* 2015;11–12.
- Theise ND, Curado MP, Franceschi S, et al. Tumours of the liver and intrahepatic bile ducts. In: Bosman FT, Carneiro F, editors. *WHO Classification of Tumours of the Digestive System.* Lyon: IARC Press; 2009. p. 195–261.
- Yoneda N, Sato Y, Kitao A, et al. Epidermal growth factor induces cytokeratin 19 expression accompanied by increased growth abilities in human hepatocellular carcinoma. *Lab Invest.* 2011;91:262–72.



4. Durnez A, Verslype C, Nevens F, et al. The clinicopathological and prognostic relevance of cytokeratin 7 and 19 expression in hepatocellular carcinoma. A possible progenitor cell origin. *Histopathology*. 2006;49:138–51.
5. Uenishi T, Kubo S, Yamamoto T, et al. Cytokeratin 19 expression in hepatocellular carcinoma predicts early postoperative recurrence. *Cancer Sci*. 2003;94:851–77.
6. Wu PC, Fang JW, Lau VK, et al. Classification of hepatocellular carcinoma according to hepatocellular and biliary differentiation markers. Clinical and biological implications. *Am J Pathol*. 1996;149:1167–75.
7. Aishima S, Nishihara Y, Kuroda Y, et al. Histologic characteristics and prognostic significance in small hepatocellular carcinoma with biliary differentiation: subdivision and comparison with ordinary hepatocellular carcinoma. *Am J Surg Pathol*. 2007;31:783–91.
8. Kim H, Choi GH, Na DC, et al. Human hepatocellular carcinomas with "Stemness"-related marker expression: keratin 19 expression and a poor prognosis. *Hepatology*. 2011;54:1707–17.
9. Lee CW, Kuo WL, Yu MC, et al. The expression of cytokeratin 19 in lymph nodes was a poor prognostic factor for hepatocellular carcinoma after hepatic resection. *World J Surg Oncol*. 2013;11:136.
10. Fatourou E, Koskinas J, Karandrea D, et al. Keratin 19 protein expression is an independent predictor of survival in human hepatocellular carcinoma. *Eur J Gastroenterol Hepatol*. 2015;27:1094–102.
11. Govaere O, Komuta M, Berkers J, et al. Keratin 19: a key role player in the invasion of human hepatocellular carcinomas. *Gut*. 2014;63:674–85.
12. Shimada K, Nakamura M, et al. Syndecan-1, a new target molecule involved in progression of androgen-independent prostate cancer. *Cancer Sci*. 2009;100:1248–54.
13. Crawford M, Brawner E, Batte K, et al. MicroRNA-126 inhibits invasion in non-small cell lung carcinoma cell lines. *Biochem Biophys Res Commun*. 2008;373:607–12.
14. Shimada K, Anai S, Marco DA, et al. Cyclooxygenase 2-dependent and independent activation of Akt through casein kinase 2a contributes to human bladder cancer cell survival. *BMC Urol*. 2011;11:8.
15. Shimada K, Nakamura M, Ishida E, et al. c-Jun NH2 terminal kinase activation and decreased expression of mitogen-activated protein kinase phosphatase-1 play important roles in invasion and angiogenesis of urothelial carcinomas. *Am J Pathol*. 2007;171:1003–12.
16. Shimada K, Anai S, Fujii T, et al. Syndecan-1 (CD138) contributes to prostate cancer progression by stabilizing tumour-initiating cells. *J Pathol*. 2013;231:495–504.
17. Nakamura M, Ishida E, Shimada K, et al. Frequent HRK inactivation associated with low apoptotic index in secondary glioblastomas. *Acta Neuropathol*. 2005;110:402–10.
18. Moll R, Divo M, Langbein L. The human keratins: biology and pathology. *Histochem Cell Biol*. 2008;129:705–33.
19. Bader BL, Magin TM, Hatzfeld M, Franke WW. Amino acid sequence and gene organization of cytokeratin no. 19, an exceptional tail-less intermediate filament protein. *EMBO J*. 1986;5:1865–75.
20. Harada N, Tamai Y, Ishikawa T, et al. Intestinal polyposis in mice with a dominant stable mutation of the beta-catenin gene. *EMBO J*. 1999;18:5931–42.
21. Ozturk M, Arslan-Ergul A, Bagislar S, et al. Senescence and immortality in hepatocellular carcinoma. *Cancer Lett*. 2009;286:103–13.
22. Droufakou S, Deshmane V, Roylance R, et al. Multiple ways of silencing E-cadherin gene expression in lobular carcinoma of the breast. *Int J Cancer*. 2001;92:404–8.
23. Bergers G, Benjamin LE. Tumorigenesis and the angiogenic switch. *Nat Rev Cancer*. 2003;3:401–10.
24. Auguste P, Gürsel DB, Lemièrre S, et al. Inhibition of fibroblast growth factor/fibroblast growth factor receptor activity in glioma cells impedes tumor growth by both angiogenesis-dependent and -independent mechanisms. *Cancer Res*. 2001;61:1717–26.
25. Watanabe K, Hasegawa Y, Yamashita H, et al. Vasohibin as an endothelium-derived negative feedback regulator of angiogenesis. *J Clin Invest*. 2004;114:898–907.
26. Sato Y. The vasohibin family: a novel family for angiogenesis regulation. *J Biochem*. 2013;153:5–11.
27. Murakami K, Kasajima A, Kawagishi N, et al. The prognostic significance of vasohibin 1-associated angiogenesis in patients with hepatocellular carcinoma. *Hum Pathol*. 2014;45:589–97.
28. Wang Q, Tian X, Zhang C, et al. Upregulation of vasohibin-1 expression with angiogenesis and poor prognosis of hepatocellular carcinoma after curative surgery. *Med Oncol*. 2012;29:2727–36.

Submit your next manuscript to BioMed Central and we will help you at every step:

- We accept pre-submission inquiries
- Our selector tool helps you to find the most relevant journal
- We provide round the clock customer support
- Convenient online submission
- Thorough peer review
- Inclusion in PubMed and all major indexing services
- Maximum visibility for your research

Submit your manuscript at  
[www.biomedcentral.com/submit](http://www.biomedcentral.com/submit)

